## 11-year-old, female/spayed, Shih Tzu

#### **History**

Several days of decreased appetite and apparent discomfort

### **Physical Examination**

Painful on abdominal palpation

### Radiographic Findings

- Several lytic vertebral lesions
- Most severe at L4 vertebral body



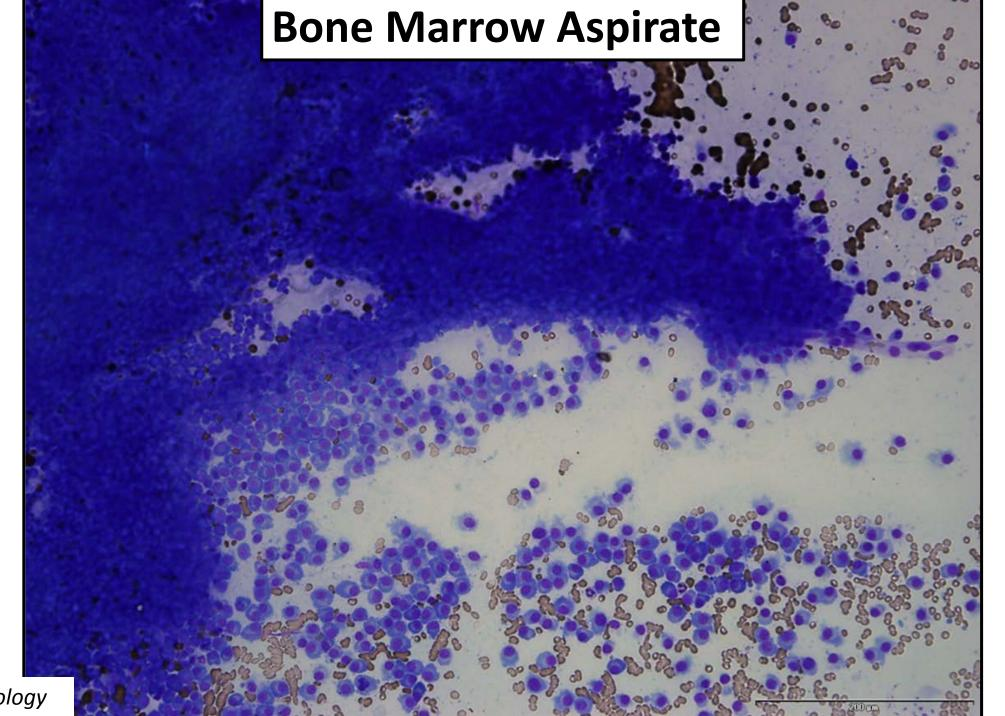



Clinical Pathology

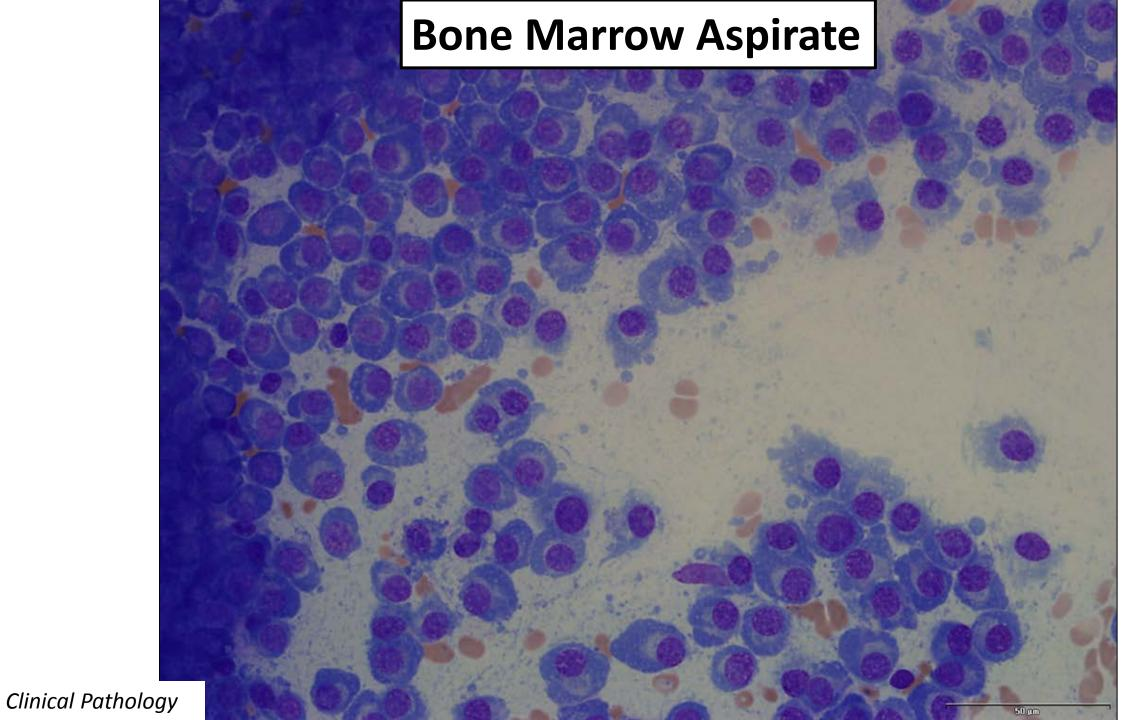



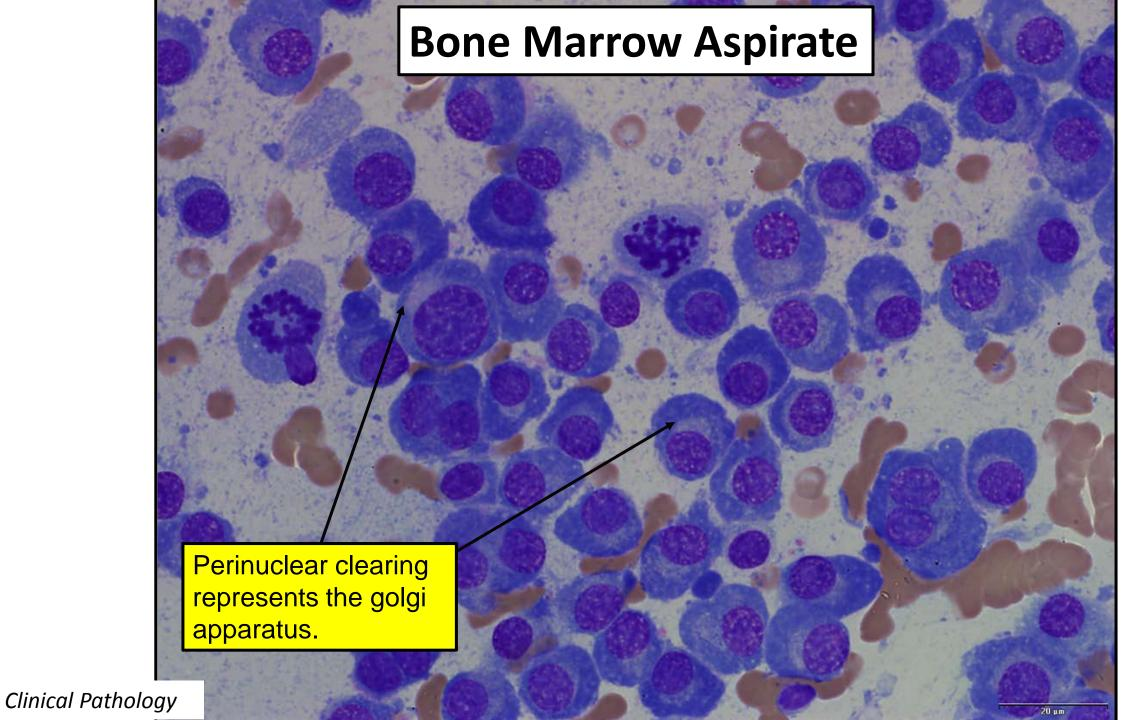



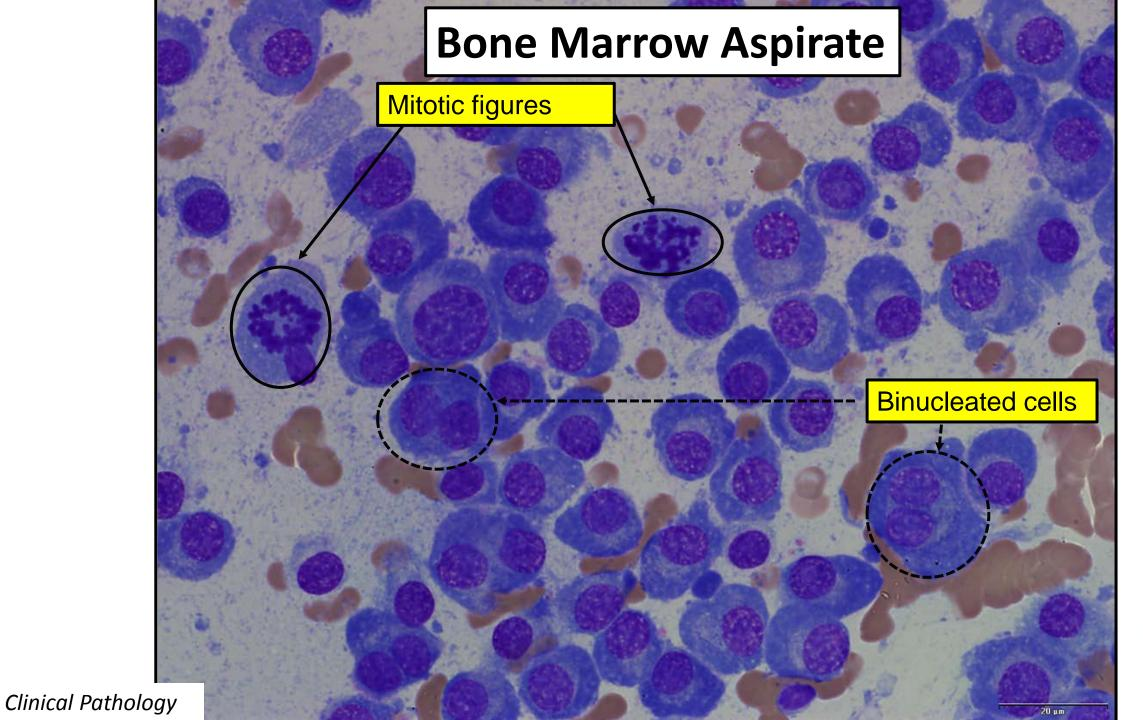



# All nucleated cells are plasma cells Cytologic Diagnosis: Myeloma

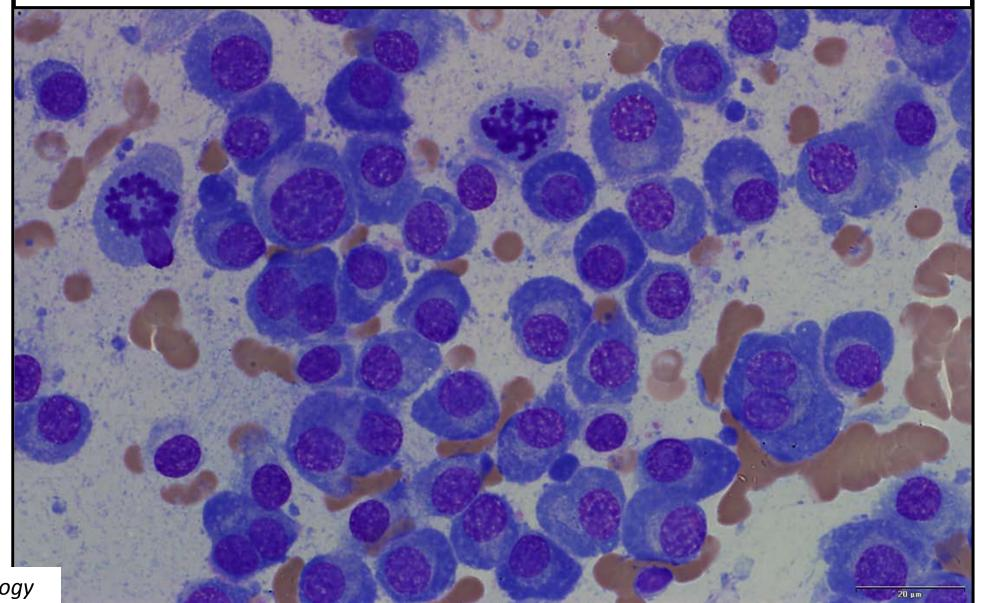



Clinical Pathology